What is the **role of fixation** in individuals with Degenerative Cervical Myelopathy, treated at **multiple levels** posteriorly?



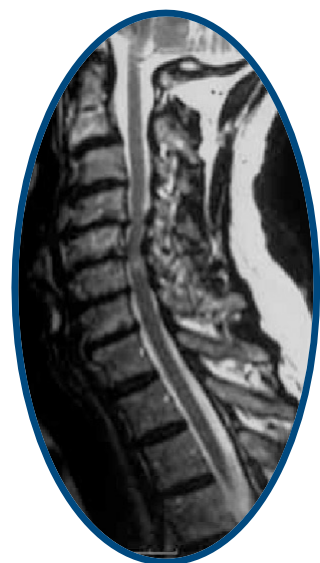

Pragmatic
Randomized Controlled Trial



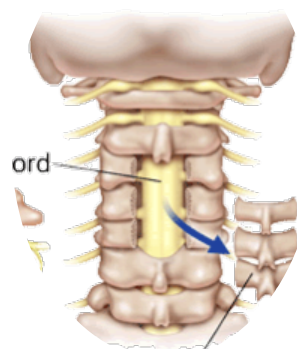

VS



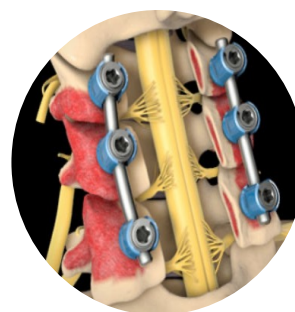

396 Patients

40 Centres

Jan 2022

P: Multilevel DCM

I: Laminectomy/Fixation

C: Laminectomy

O: mJOA 24 Months

O²:

Pain

QoL

Cost

Adverse Events



3 Year Research Fellowship, with PhD Funding



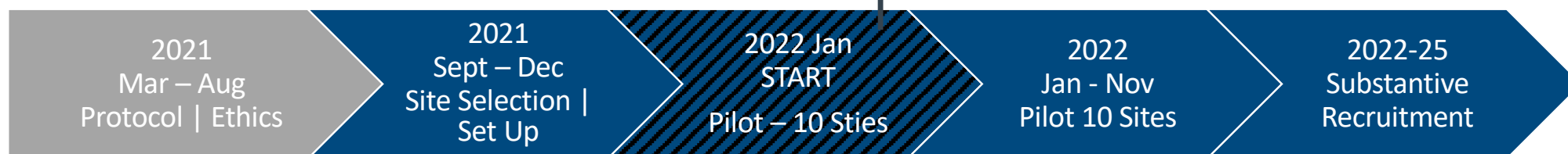

MORE INFO



MORE INFO

Parallel Projects with



Guidelines: Return to Sport / Exercise

Guidelines: Asymptomatic Cord Compression

Guidelines: Mild DCM

Join the team?

• Mark Kotter | Benjamin Davies Email: bd375@cam.ac.uk

